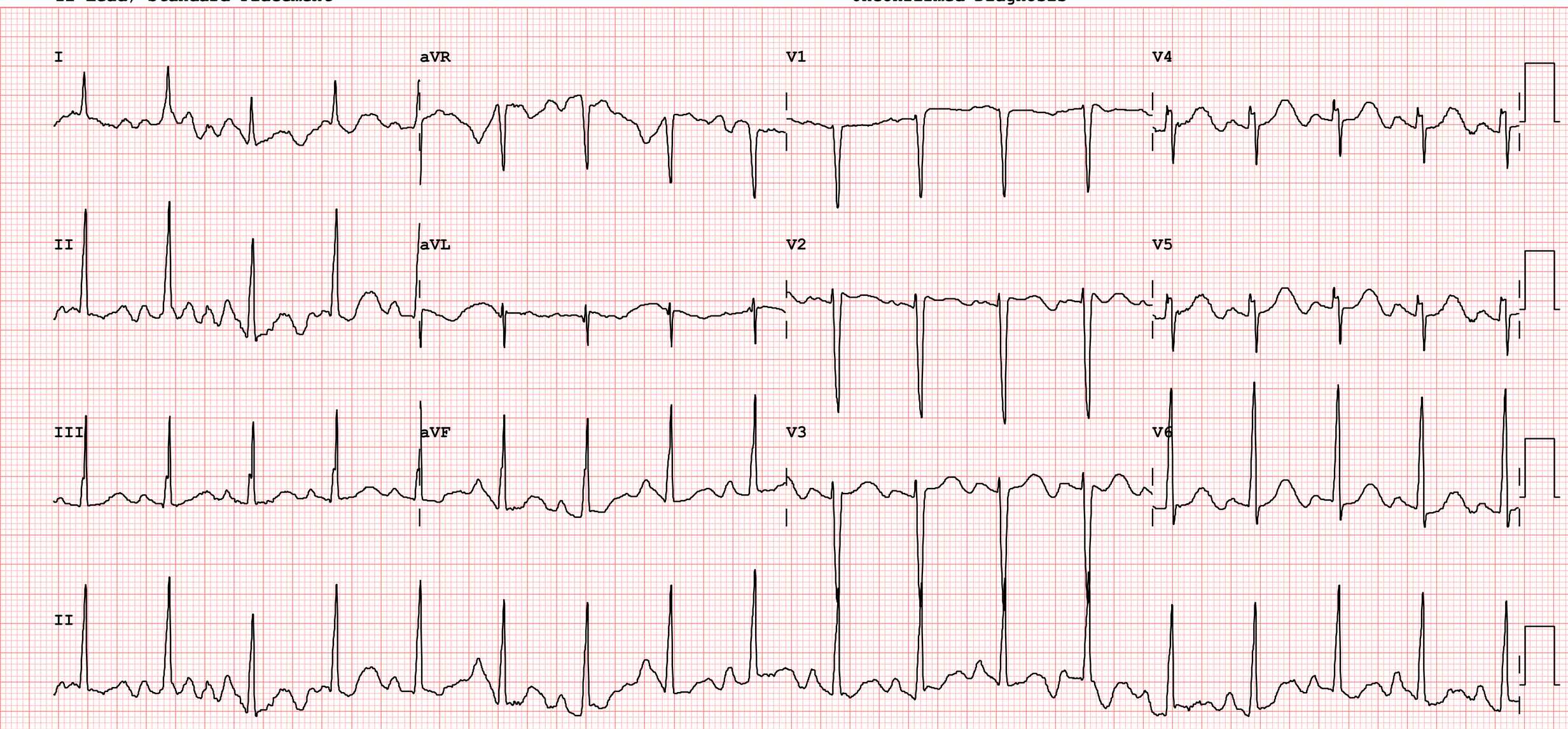
POOJARI RAJAMANI 24/12/2020 16:45:30

32 Years Female SRINIVASA HEART CENTRE,HNK,WGL.

Rate	105	. SINUS TACHYCARDIA.....rate> 99
RR	571	. PROMINENT P WAVES, NONDIAGNOSTIC.....wide/notched/biphasic P waves
PR	178	. RSR' IN V1 OR V2, PROBABLY NORMAL VARIANT.....small R' only
QRSD	89	. ST ELEV, PROBABLE NORMAL EARLY REPOL PATTERN.....ST elevation, age<55
QT	385	. PROLONGED QT INTERVAL.....QTc >495mS
QTcB	509	
QTcF	464	
--AXIS--		
P	59	
QRS	65	
T	88	

- ABNORMAL ECG -

12 Lead; Standard Placement Unconfirmed Diagnosis



Device: Speed: 25 mm/sec Limb: 10 mm/mV Chest: 10.0 mm/mV F 60~ 0.15-150 Hz 100B CL P?